Stratus OCT™

Clinical References



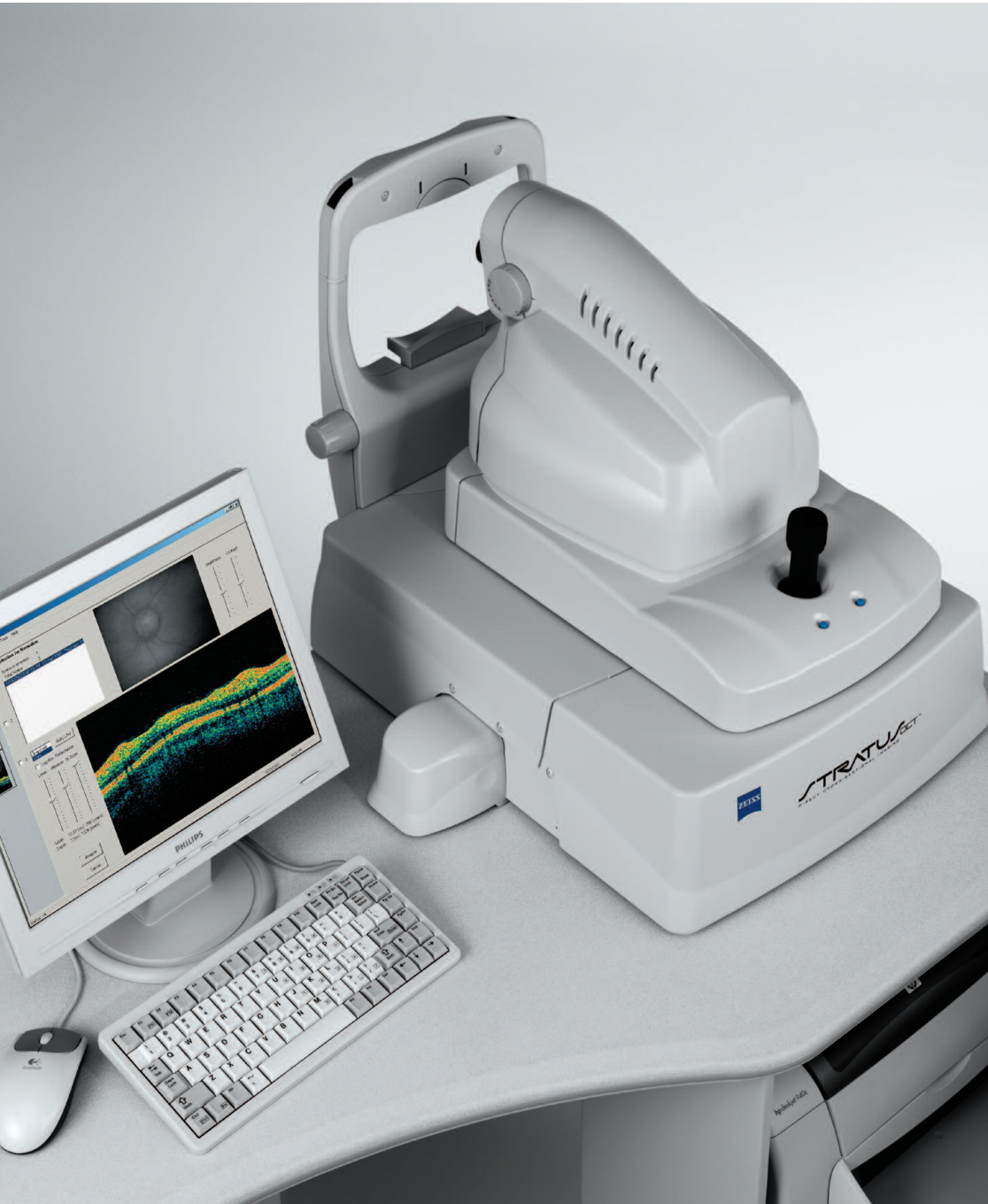

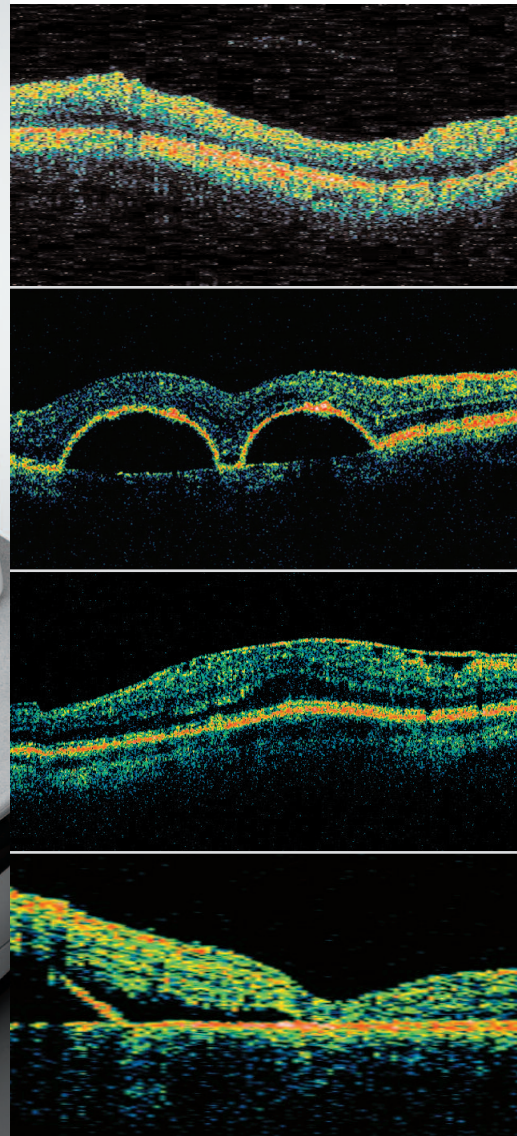

Clinical Papers

Glaucoma

1. Budenz DL, Chang RT, Huang X, Knighton RW, Tielsch JM. "Reproducibility of retinal nerve fiber thickness measurements using the Stratus OCT in normal and glaucomatous eyes." *Invest Ophthalmol Vis Sci*. 2005 Jul;46(7):2440-3. PMID: 15980233

2. Kim DM, Hwang US, Park KH, Kim SH. "Retinal nerve fiber layer thickness in the fellow eyes of normal-tension glaucoma patients with unilateral visual field defect." *Am J Ophthalmol*. 2005 Jul;140(1):165-6. PMID: 16038674

3. Wollstein G, Schuman JS, Price LL, Aydin A, Stark PC, Hertzmark E, Lai E, Ishikawa H, Mattox C, Fujimoto JG, Paunescu LA. "Optical coherence tomography longitudinal evaluation of retinal nerve fiber layer thickness in glaucoma." *Arch Ophthalmol*. 2005 Apr;123(4):464-70. PMID: 15824218

4. Savini G, Zanini M, Carelli V, Sadun AA, Ross-Cisneros FN, Barboni P. "Correlation between retinal nerve fibre layer thickness and optic nerve head size: an optical coherence tomography study." *Br J Ophthalmol*. 2005 Apr;89(4):489-92. PMID: 15774930

5. Hess DB, Asrani SG, Bhide MG, Enyedi LB, Stinnett SS, Freedman SF. "Macular and retinal nerve fiber layer analysis of normal and glaucomatous eyes in children using optical coherence tomography." *Am J Ophthalmol*. 2005 Mar;139(3):509-17. PMID: 15767062

6. Choi MG, Han M, Kim YI, Lee JH. "Comparison of glaucomatous parameters in normal, ocular hypertensive and glaucomatous eyes using optical coherence tomography 3000." *Korean J Ophthalmol*. 2005 Mar;19(1):40-6. PMID: 15929486

7. Leung CK, Chan WM, Yung WH, Ng AC, Woo J, Tsang MK, Tse RK. "Comparison of macular and peripapillary measurements for the detection of glaucoma: an optical coherence tomography study." *Ophthalmology*. 2005 Mar;112(3):391-400. PMID: 15745764

8. Medeiros FA, Zangwill LM, Bowd C, Vessani RM, Susanna R Jr, Weinreb RN. "Evaluation of retinal nerve fiber layer, optic nerve head, and macular thickness measurements for glaucoma detection using optical coherence tomography." *Am J Ophthalmol*. 2005 Jan;139(1):44-55. PMID: 15652827

9. Wollstein G, Ishikawa H, Wang J, Beaton SA, Schuman JS. "Comparison of three optical coherence tomography scanning areas for detection of glaucomatous damage." *Am J Ophthalmol*. 2005 Jan;139(1):39-43. PMID: 15652826

10. Budenz DL, Michael A, Chang RT, McSoley J, Katz J. "Sensitivity and specificity of the Stratus OCT for perimetric glaucoma." *Ophthalmology*. 2005 Jan;112(1):3-9. PMID: 15629813

11. Sanchez-Galeana CA, Bowd C, Zangwill LM, Sample PA, Weinreb RN. "Short-wavelength automated perimetry results are correlated with optical coherence tomography retinal nerve fiber layer thickness measurements in glaucomatous eyes." *Ophthalmology*. 2004 Oct;111(10):1866-72. PMID: 15465548

12. Wollstein G, Schuman JS, Price LL, Aydin A, Beaton SA, Stark PC, Fujimoto JG, Ishikawa H. "Optical coherence tomography (OCT) macular and peripapillary retinal nerve fiber layer measurements and automated visual fields." *Am J Ophthalmol.* 2004 Aug;138(2):218-25. PMID: 15289130
-
13. Mok KH, Lee VW, So KF. "Retinal nerve fiber loss in high- and normal-tension glaucoma by optical coherence tomography." *Optom Vis Sci.* 2004 May;81(5):369-72. PMID: 15181362
-
14. El Beltagi TA, Bowd C, Boden C, Amini P, Sample PA, Zangwill LM, Weinreb RN. "Retinal nerve fiber layer thickness measured with optical coherence tomography is related to visual function in glaucomatous eyes." *Ophthalmology.* 2003 Nov;110(11):2185-91. PMID: 14597528
-
15. Aydin A, Wollstein G, Price LL, Fujimoto JG, Schuman JS. "Optical coherence tomography assessment of retinal nerve fiber layer thickness changes after glaucoma surgery." *Ophthalmology.* 2003 Aug;110(8):1506-11. PMID: 12917164
-
16. Varma R, Bazzaz S, Lai M. "Optical tomography-measured retinal nerve fiber layer thickness in normal latinos." *Invest Ophthalmol Vis Sci.* 2003 Aug;44(8):3369-73. PMID: 12882783
-
17. Lederer DE, Schuman JS, Hertzmark E, Heltzer J, Velazques LJ, Fujimoto JG, Mattox C. "Analysis of macular volume in normal and glaucomatous eyes using optical coherence tomography." *Am J Ophthalmol.* 2003 Jun;135(6):838-43. PMID: 12788124
-
18. Mok KH, Lee VW, So KF. "Retinal nerve fiber loss pattern in high-tension glaucoma by optical coherence tomography." *J Glaucoma.* 2003 Jun;12(3):255-9. PMID: 12782845
-
19. Kee C, Cho C. "Evaluation of retinal nerve fiber layer thickness in the area of apparently normal hemifield in glaucomatous eyes with optical coherence tomography." *J Glaucoma.* 2003 Jun;12(3):250-4. PMID: 12782844
-
20. Kanamori A, Nakamura M, Escano MF, Seya R, Maeda H, Negi A. "Evaluation of the glaucomatous damage on retinal nerve fiber layer thickness measured by optical coherence tomography." *Am J Ophthalmol.* 2003 Apr;135(4):513-20. PMID: 12654369
-
21. Greenfield DS, Bagga H, Knighton RW. "Macular thickness changes in glaucomatous optic neuropathy detected using optical coherence tomography." *Arch Ophthalmol.* 2003 Jan;121(1):41-6. PMID: 12523883
-
22. Guedes V, Schuman JS, Hertzmark E, Wollstein G, Correnti A, Mancini R, Lederer D, Voskanian S, Velazquez L, Pakter HM, Pedut-Kloizman T, Fujimoto JG, Mattox C. "Optical coherence tomography measurement of macular and nerve fiber layer thickness in normal and glaucomatous human eyes." *Ophthalmology.* 2003 Jan;110(1):177-89. PMID: 12511364

Diabetic Retinopathy

1. Hussain A, Hussain N, Nutheti R. "Comparison of mean macular thickness using optical coherence tomography and visual acuity in diabetic retinopathy." *Clin Experiment Ophthalmol.* 2005 Jun;33(3):240-5. PMID: 15932526

2. Ciardella AP, Klancnik J, Schiff W, Barile G, Langton K, Chang S. "Intravitreal triamcinolone for the treatment of refractory diabetic macular oedema with hard exudates: an optical coherence tomography study." *Br J Ophthalmol*. 2004 Sep;88(9):1131-6. PMID: 15317702

3. Browning DJ, McOwen MD, Bowen RM Jr, O'Marah TL. "Comparison of the clinical diagnosis of diabetic macular edema with diagnosis by optical coherence tomography." *Ophthalmology*. 2004 Apr;111(4):712-5. PMID: 15051203

4. Brown JC, Solomon SD, Bressler SB, Schachat AP, DiBernardo C, Bressler NM. "Detection of diabetic foveal edema: contact lens biomicroscopy compared with optical coherence tomography." *Arch Ophthalmol*. 2004 Mar;122(3):330-5. PMID: 15006844

5. Campochiaro PA; C99-PKC412-003 Study Group. "Reduction of diabetic macular edema by oral administration of the kinase inhibitor PKC412." *Invest Ophthalmol Vis Sci*. 2004 Mar;45(3):922-31. PMID: 14985312

6. Frank RN, Schulz L, Abe K, Iezzi R. "Temporal variation in diabetic macular edema measured by optical coherence tomography." *Ophthalmology*. 2004 Feb;111(2):211-7. PMID: 15019364

7. Kang SW, Park CY, Ham DI. "The correlation between fluorescein angiographic and optical coherence tomographic features in clinically significant diabetic macular edema." *Am J Ophthalmol*. 2004 Feb;137(2):313-22. PMID: 14962423

Retinal Dystrophy

1. Apushkin MA, Fishman GA, Janowicz MJ. "Correlation of optical coherence tomography findings with visual acuity and macular lesions in patients with X-linked retinoschisis." *Ophthalmology*. 2005 Mar;112(3):495-501. PMID: 15745780

2. Kim JW, Boes DA, Kinyoun JL. "Optical coherence tomography of bilateral posterior microphthalmos with papillomacular fold and novel features of retinoschisis and dialysis." *Am J Ophthalmol*. 2004 Sep;138(3):480-1. PMID: 15364236

3. Benhamou N, Messas-Kaplan A, Cohen Y, Gaudric A, Souied EH, Soubrane G, Avni I. "Adult-onset foveomacular vitelliform dystrophy with OCT 3." *Am J Ophthalmol*. 2004 Aug;138(2):294-6. PMID: 15289144

4. Meirelles RL, Aggio FB, Costa RA, Farah ME. "Stratus optical coherence tomography in unilateral colobomatous excavation of the optic disc and secondary retinoschisis." *Graefes Arch Clin Exp Ophthalmol*. 2004 Aug 4 PMID: 15293058

Retinal Detachment

1. Ratiglia R, Osnaghi S, Bindella A, Pirondini C. "Posterior traction retinal detachment in highly myopic eyes: clinical features and surgical outcome as evaluated by optical coherence tomography." *Retina*. 2005 Jun;25(4):473-8. PMID: 15933595

2. Wang Y, Li SY, Zhu M, Chen SJ, Liu Y, Men XH, Gillies M, Larsson J. "Metamorphopsia after successful retinal detachment surgery: an optical coherence tomography study." *Acta Ophthalmol Scand*. 2005 Apr;83(2):168-71. PMID: 15799727

3. Leclaire-Collet A, Muraine M, Menard JF, Brasseur G. "Predictive visual outcome after macula-off retinal detachment surgery using optical coherence tomography." *Retina*. 2005 Jan;25(1):44-53. PMID: 15655440

4. Baba T, Hirose A, Moriyama M, Mochizuki M. "Tomographic image and visual recovery of acute macula-off rhegmatogenous retinal detachment." *Graefes Arch Clin Exp Ophthalmol*. 2004 Jul;242(7):576-81. Epub 2004 Mar 02. PMID: 14997321

5. Maruyama Y, Kishi S. "Tomographic features of serous retinal detachment in Vogt-Koyanagi-Harada syndrome." *Ophthalmic Surg Lasers Imaging*. 2004 May-Jun;35(3):239-42. PMID: 15185793

6. Yetik H, Guzel H, Ozkan S. "Structural features of attached retina in rhegmatogenous retinal detachments." *Retina*. 2004 Feb;24(1):63-8. PMID: 15076946

Other Retina

1. Ozdemir H, Karacorlu M, Karacorlu S. "Serous macular detachment in central retinal vein occlusion." *Retina*. 2005 Jul-Aug;25(5):561-3. PMID: 16077350

2. Stewart MW, Brazis PW, Barrett KM, Eidelman BH, Mendez JC. "Optical coherence tomography in a case of bilateral neuroretinitis." *J Neuroophthalmol*. 2005 Jun;25(2):131-3. PMID: 15937438

3. Eandi CM, Chung JE, Cardillo-Piccolino F, Spaide RF. "Optical coherence tomography in unilateral resolved central serous chorioretinopathy." *Retina*. 2005 Jun;25(4):417-21. PMID: 15933586

4. Montero JA, Ruiz-Moreno JM. "Optical coherence tomography characterisation of idiopathic central serous chorioretinopathy." *Br J Ophthalmol*. 2005 May;89(5):562-4. PMID: 15834085

5. Shields CL, Mashayekhi A, Materin MA, Luo CK, Marr BP, Demirci H, Shields JA. "Optical coherence tomography of choroidal nevus in 120 patients." *Retina*. 2005 Apr-May;25(3):243-52. PMID: 15805899

6. Emfietzoglou I, Grigoropoulos V, Kipiotti A, Alimisi S, Theodossiadis PG, Theodossiadis GP. "Optical coherence tomography appearance of "drusenoid" pigment epithelial detachment." *Ophthalmic Surg Lasers Imaging*. 2005 Mar-Apr;36(2):147-50. PMID: 15792317

7. Apushkin MA, Fishman GA, Janowicz MJ. "Correlation of optical coherence tomography findings with visual acuity and macular lesions in patients with X-linked retinoschisis." *Ophthalmology*. 2005 Mar;112(3):495-501. PMID: 15745780

8. Piccolino FC, de la Longrais RR, Ravera G, Eandi CM, Ventre L, Abdollahi A, Manea M. "The foveal photoreceptor layer and visual acuity loss in central serous chorioretinopathy." *Am J Ophthalmol*. 2005 Jan;139(1):87-99. PMID: 15652832

9. Jorge R, Costa RA, Quirino LS, Paques MW, Calucci D, Cardillo JA, Scott IU. "Optical coherence tomography findings in patients with late solar retinopathy." *Am J Ophthalmol*. 2004 Jun;137(6):1139-43. PMID: 15183809

10. Taban M, Boyer DS, Thomas EL, Taban M. "Chronic central serous chorioretinopathy: photodynamic therapy." *Am J Ophthalmol*. 2004 Jun;137(6):1073-80. PMID: 15183792

11. Eriksson U, Larsson E, Holmstrom G. "Optical coherence tomography in the diagnosis of juvenile X-linked retinoschisis." *Acta Ophthalmol Scand*. 2004 Apr;82(2):218-23. PMID: 15043546

12. Kaushik S, Gupta V, Gupta A. "Optical coherence tomography findings in solar retinopathy." *Ophthalmic Surg Lasers Imaging*. 2004 Jan-Feb;35(1):52-5. PMID: 14750764

13. Soucek P, Cihelkova I. "Evaluation of subretinal fluid absorption by optical coherence tomography in circumscribed choroidal hemangioma after photodynamic therapy with Verteporfin." *Neuro Endocrinol Lett*. 2004 Feb-Apr;25(1-2):109-14. PMID: 15159693

14. Ozdemir H, Karacorlu S, Karacorlu M. "Optical coherence tomography findings in familial foveal retinoschisis." *Am J Ophthalmol*. 2004 Jan;137(1):179-81. PMID: 14700666

15. Espinoza G, Rosenblatt B, Harbour JW. "Optical coherence tomography in the evaluation of retinal changes associated with suspicious choroidal melanocytic tumors." *Am J Ophthalmol*. 2004 Jan;137(1):90-5. PMID: 14700649

16. Muscat S, Parks S, Kemp E, Keating D. "Secondary retinal changes associated with choroidal naevi and melanomas documented by optical coherence tomography." *Br J Ophthalmol*. 2004 Jan;88(1):120-4. PMID: 14693788

17. Meyer CH, Rodrigues EB, Mennel S. "Acute commotio retinae determined by cross-sectional optical coherence tomography." *Eur J Ophthalmol*. 2003 Nov-Dec;13(9-10):816-8. PMID: 14700108

Macular Edema

1. Catier A, Tadayoni R, Paques M, Erginay A, Haouchine B, Gaudric A, Massin P. "Characterization of macular edema from various etiologies by optical coherence tomography." *Am J Ophthalmol*. 2005 Aug;140(2):200-6. PMID: 15992752

2. Browning DJ, Fraser CM. "Regional patterns of sight-threatening diabetic macular edema." *Am J Ophthalmol*. 2005 Jul;140(1):117-24. PMID: 15953575

3. Oliveira TL, Andrade RE, Muccioli C, Sallum J, Belfort R Jr. "Cystoid macular edema in gyrate atrophy of the choroid and retina: a fluorescein angiography and optical coherence tomography evaluation." *Am J Ophthalmol*. 2005 Jul;140(1):147-9. PMID: 16038665

4. Shimura M, Saito T, Yasuda K, Tamai M. "Clinical course of macular edema in two cases of interferon-associated retinopathy observed by optical coherence tomography." *Jpn J Ophthalmol*. 2005 May-Jun;49(3):231-4. PMID: 15944830

5. Gaucher D, Tadayoni R, Erginay A, Haouchine B, Gaudric A, Massin P. "Optical coherence tomography assessment of the vitreoretinal relationship in diabetic macular edema." *Am J Ophthalmol*. 2005 May;139(5):807-13. PMID: 15860284

6. Larsson J, Zhu M, Sutter F, Gillies MC. "Relation between reduction of foveal thickness and visual acuity in diabetic macular edema treated with intravitreal triamcinolone." *Am J Ophthalmol*. 2005 May;139(5):802-6. PMID: 15860283

7. Ozdek SC, Erdinc MA, Gurelik G, Aydin B, Bahceci U, Hasanreisoglu B. "Optical coherence tomographic assessment of diabetic macular edema: comparison with fluorescein angiographic and clinical findings." *Ophthalmologica*. 2005 Mar-Apr;219(2):86-92. PMID: 15802932

8. Apushkin MA, Fishman GA, Janowicz MJ. "Monitoring cystoid macular edema by optical coherence tomography in patients with retinitis pigmentosa." *Ophthalmology*. 2004 Oct;111(10):1899-904. PMID: 15465554

9. Karatas M, Ramirez JA, Ophir A. "Diabetic vitreopapillary traction and macular oedema." *Eye*. 2004 Sep 3 PMID: 15359258

10. Ip MS, Gottlieb JL, Kahana A, Scott IU, Altaweel MM, Blodi BA, Gangnon RE, Puliafito CA. "Intravitreal triamcinolone for the treatment of macular edema associated with central retinal vein occlusion." *Arch Ophthalmol*. 2004 Aug;122(8):1131-6. PMID: 15302652

11. Browning DJ, Fraser CM. "Optical coherence tomography to detect macular edema in the presence of asteroid hyalosis." *Am J Ophthalmol*. 2004 May;137(5):959-61. PMID: 15126175

12. Markomichelakis NN, Halkiadakis I, Pantelia E, Peponis V, Patelis A, Theodossiadis P, Theodossiadis G. "Patterns of macular edema in patients with uveitis: qualitative and quantitative assessment using optical coherence tomography." *Ophthalmology*. 2004 May;111(5):946-53. PMID: 15121373

13. Karacorlu M, Ozdemir H, Karacorlu S. "Intravitreal triamcinolone acetate for the treatment of chronic pseudophakic cystoid macular oedema." *Acta Ophthalmol Scand*. 2003 Dec;81(6):648-52. PMID: 14641270

14. Peyman GA, Canakis C, Livir-Rallatos C, Conway MD. "The effect of internal limiting membrane peeling on chronic recalcitrant pseudophakic cystoid macular edema: a report of two cases." *Am J Ophthalmol*. 2002 Apr;133(4):571-2. PMID: 11931800

Macular Degeneration

1. Emerson GG, Ghazi NG. "Spontaneous rip of the retinal pigment epithelium with a macular hole in neovascular age-related macular degeneration." *Am J Ophthalmol*. 2005 Aug;140(2):316-8. PMID: 16086957

2. Costa RA, Calucci D, Paccola L, Jorge R, Cardillo JA, Castro JC, Scott IU. "Occult chorioretinal anastomosis in age-related macular degeneration: a prospective study by optical coherence tomography." *Am J Ophthalmol*. 2005 Jul;140(1):107-16. PMID: 15963937

3. Salinas-Alaman A, Garcia-Layana A, Maldonado MJ, Sainz-Gomez C, Alvarez-Vidal A. "Using optical coherence tomography to monitor photodynamic therapy in age related macular degeneration." *Am J Ophthalmol*. 2005 Jul;140(1):23-8. PMID: 15922284

4. Sato T, Iida T, Hagimura N, Kishi S. "Correlation of optical coherence tomography with angiography in retinal pigment epithelial detachment associated with age-related macular degeneration." *Retina*. 2004 Dec;24(6):910-4. PMID: 15579989

5. Panozzo G, Mercanti A. "Optical coherence tomography findings in myopic traction maculopathy." *Arch Ophthalmol*. 2004 Oct;122(10):1455-60. PMID: 15477456

6. Kim SG, Lee SC, Seong YS, Kim SW, Kwon OW. "Choroidal neovascularization characteristics and its size in optical coherence tomography." *Yonsei Med J*. 2003 Oct 30;44(5):821-7. PMID: 14584098

7. Montero JA, Ruiz-Moreno JM, Tavolato M. "Follow-up of age-related macular degeneration patients treated by photodynamic therapy with optical coherence tomography 3." *Graefes Arch Clin Exp Ophthalmol*. 2003 Oct;241(10):797-802. Epub 2003 Aug 29. PMID: 14605900

8. Theodossiadis P, Panagiotidis D, Georgalas G, Moschos M, Theodossiadis G. "Retinal hemorrhage after photodynamic therapy in patients with subfoveal choroidal neovascularization caused by age-related macular degeneration." *Graefes Arch Clin Exp Ophthalmol*. 2003 Jan;241(1):13-8. PMID: 12545287

Macular Holes and Vitreoretinal Interface

1. Ito Y, Terasaki H, Takahashi A, Yamakoshi T, Kondo M, Nakamura M. "Dissociated optic nerve fiber layer appearance after internal limiting membrane peeling for idiopathic macular holes." *Ophthalmology*. 2005 Aug;112(8):1415-20. PMID: 16061095

2. Sayanagi K, Ikuno Y, Tano Y. "Macular hole diameter after vitrectomy for macular hole and retinal detachment." *Retina*. 2005 Jul-Aug;25(5):608-11. PMID: 16077358

3. Albin TA, Lakhanpal RR, Foroozan R, Holz ER. "Macular hole in cat scratch disease." *Am J Ophthalmol*. 2005 Jul;140(1):149-51. PMID: 16038666

4. Glacet-Bernard A, Zourdani A, Perrenoud F, Coscas G, Soubrane G. "Stage 3 macular hole: role of optical coherence tomography and of B-scan ultrasonography." *Am J Ophthalmol*. 2005 May;139(5):814-9. PMID: 15860285

5. Larsson J. "Vitrectomy in vitreomacular traction syndrome evaluated by ocular coherence tomography (OCT) retinal mapping." *Acta Ophthalmol Scand*. 2004 Dec;82(6):691-4. PMID: 15606465

6. Haouchine B, Massin P, Tadayoni R, Erginay A, Gaudric A. "Diagnosis of macular pseudoholes and lamellar macular holes by optical coherence tomography." *Am J Ophthalmol.* 2004 Nov;138(5):732-9. PMID: 15531306

7. Kusahara S, Teraoka Escano MF, Fujii S, Nakanishi Y, Tamura Y, Nagai A, Yamamoto H, Tsukahara Y, Negi A. "Prediction of postoperative visual outcome based on hole configuration by optical coherence tomography in eyes with idiopathic macular holes." *Am J Ophthalmol.* 2004 Nov;138(5):709-16. PMID: 15531303

8. Chan A, Duker JS, Schuman JS, Fujimoto JG. "Stage 0 macular holes: observations by optical coherence tomography." *Ophthalmology.* 2004 Nov;111(11):2027-32. PMID: 15522368

9. Sengun A, Batioglu F, Akbatur H, Atmaca L. "Vitreoretinal surgery of retinal detachment and macular hole associated with optic nerve pit: an optical coherence tomography study." *Eur J Ophthalmol.* 2004 Jul-Aug;14(4):355-7. PMID: 15309985

10. Mori K, Gehlbach PL, Sano A, Deguchi T, Yoneya S. "Comparison of epiretinal membranes of differing pathogenesis using optical coherence tomography." *Retina.* 2004 Feb;24(1):57-62. PMID: 15076945

11. Hussain N, Hussain A, Natarajan S. "Optical coherence tomographic evaluation of foveal pseudocyst in the formation of macular hole." *Indian J Ophthalmol.* 2003 Dec;51(4):353-5. PMID: 14750627

12. Sasahara M, Noami S, Takahashi M, Honda Y. "Optical coherence tomographic observations before and after macular hole formation secondary to laser injury." *Am J Ophthalmol.* 2003 Dec;136(6):1167-70. PMID: 14644236

13. Halkiadakis I, Pantelia E, Giannakopoulos N, Koutsandrea C, Markomichelakis NN. "Macular hole closure after peribulbar steroid injection." *Am J Ophthalmol.* 2003 Dec;136(6):1165-7. PMID: 14644235

14. Baba T, Hirose A, Kawazoe Y, Mochizuki M. "Optical coherence tomography for retinal detachment with a macular hole in a highly myopic eye." *Ophthalmic Surg Lasers Imaging.* 2003 Nov-Dec;34(6):483-4. PMID: 14620756

15. Higashide T, Sugiyama K. "Laminated posterior vitreous cortex associated with idiopathic macular hole." *Am J Ophthalmol.* 2003 Nov;136(5):937-9. PMID: 14597057

16. Chung J, Spaide R. "Intraretinal silicone oil vacuoles after macular hole surgery with internal limiting membrane peeling." *Am J Ophthalmol.* 2003 Oct;136(4):766-7. PMID: 14516832

17. Kang SW, Ahn K, Ham DI. "Types of macular hole closure and their clinical implications." *Br J Ophthalmol.* 2003 Aug;87(8):1015-9. PMID: 12881347

18. Imai M, Ohshiro T, Gotoh T, Imasawa M, Iijima H. "Spontaneous closure of stage 2 macular hole observed with optical coherence tomography." *Am J Ophthalmol.* 2003 Jul;136(1):187-8. PMID: 12834692

19. Sato H, Kawasaki R, Yamashita H. "Observation of idiopathic full-thickness macular hole closure in early postoperative period as evaluated by optical coherence tomography." *Am J Ophthalmol.* 2003 Jul;136(1):185-7. PMID: 12834691

20. Sou R, Kusaka S, Ohji M, Gomi F, Ikuno Y, Tano Y. "Optical coherence tomographic evaluation of a surgically treated traumatic macular hole secondary to Nd:YAG laser injury." *Am J Ophthalmol.* 2003 Apr;135(4):537-9. PMID: 12654374

21. Shaikh S, Garretson B. "Spontaneous closure of a recurrent macular hole following vitrecomy corroborated by optical coherence tomography." *Ophthalmic Surg Lasers Imaging.* 2003 Mar-Apr;34(2):172-4. PMID: 12665236

22. Liu X, Ling Y, Gao R, Zhao T, Huang J, Zheng X. "Optical coherence tomography's diagnostic value in evaluating surgical impact on idiopathic macular hole." *Chin Med J (Engl).* 2003 Mar;116(3):444-7. PMID: 12781056

23. Ito Y, Terasaki H, Suzuki T, Kojima T, Mori M, Ishikawa K, Miyake Y. "Mapping posterior vitreous detachment by optical coherence tomography in eyes with idiopathic macular hole." *Am J Ophthalmol.* 2003 Mar;135(3):351-5. PMID: 12614753

24. Hagemann LF, Costa RA, Ferreira HM, Farah ME. "Optical coherence tomography of a traumatic Neodymium:YAG laser-induced macular hole." *Ophthalmic Surg Lasers Imaging.* 2003 Jan-Feb;34(1):57-9. PMID: 12570007

Other Macula

1. Chan A, Duker JS. "A standardized method for reporting changes in macular thickening using optical coherence tomography." *Arch Ophthalmol.* 2005 Jul;123(7):939-43. PMID: 16009835

2. Men G, Batioglu F, Ozkan SS, Atilla H, Ozdamar Y, Aslan O. "Best's vitelliform macular dystrophy with pseudohypopyon: an optical coherence tomography study." *Am J Ophthalmol.* 2004 May;137(5):963-5. PMID: 15126177

3. Garcia-Arumi J, Corcostegui Guraya B, Boixadera Espax A, Martinez Castillo V, Sararols Ramsay L, Motta RM. "Optical coherence tomography in optic pit maculopathy managed with vitrectomy-laser-gas." *Graefes Arch Clin Exp Ophthalmol.* 2004 Apr 7 PMID: 15069565

4. Voo I, Mavrofrides EC, Puliafito CA. "Clinical applications of optical coherence tomography for the diagnosis and management of macular diseases." *Ophthalmol Clin North Am.* 2004 Mar;17(1):21-31. PMID: 15102511

5. Meyer CH, Rodrigues EB. "Optic disc pit maculopathy after blunt ocular trauma." *Eur J Ophthalmol.* 2004 Jan-Feb;14(1):71-3. PMID: 15005591

6. Sanfilippo P, Troutbeck R, Vandeleur K, Lenton L. "Optical coherence tomography of adult-onset foveamacular vitelliform dystrophy." *Clin Experiment Ophthalmol.* 2004 Feb;32(1):114-8. PMID: 14746609

Other Ophthalmic Applications

1. Shields CL, Materin MA, Shields JA. "Review of optical coherence tomography for intraocular tumors." *Curr Opin Ophthalmol*. 2005 Jun;16(3):141-54. Review. PMID: 15870570

2. Wu S, Slakter JS, Shields JA, Spaide RF. "Cancer-associated nummular loss of the pigment epithelium." *Am J Ophthalmol*. 2005 May;139(5):933-5. PMID: 15860313

3. Savini G, Barboni P, Valentino ML, Montagna P, Cortelli P, De Negri AM, Sadun F, Bianchi S, Longanesi L, Zanini M, Carelli V. "Retinal nerve fiber layer evaluation by optical coherence tomography in unaffected carriers with Leber's hereditary optic neuropathy mutations." *Ophthalmology*. 2005 Jan;112(1):127-31. PMID: 15629832

4. Shields CL, Mashayekhi A, Luo CK, Materin MA, Shields JA. "Optical coherence tomography in children: analysis of 44 eyes with intraocular tumors and simulating conditions." *J Pediatr Ophthalmol Strabismus*. 2004 Nov-Dec;41(6):338-44. PMID: 15609518

5. Inzelberg R, Ramirez JA, Nisipeanu P, Ophir A. "Retinal nerve fiber layer thinning in Parkinson disease." *Vision Res*. 2004 Nov;44(24):2793-7. PMID: 15342223

6. Meyer CH, Rodrigues EB, Mennel S, Schmidt JC. "Optical coherence tomography in a case of Bietti's crystalline dystrophy." *Acta Ophthalmol Scand*. 2004 Oct;82(5):609-12. PMID: 15453864

7. Monteiro ML, Leal BC, Rosa AA, Bronstein MD. "Optical coherence tomography analysis of axonal loss in band atrophy of the optic nerve." *Br J Ophthalmol*. 2004 Jul;88(7):896-9. PMID: 15205233

8. Patel CK, Chen SD, Farmery AD. "Optical coherence tomography under general anesthesia in a child with nystagmus." *Am J Ophthalmol*. 2004 Jun;137(6):1127-9. PMID: 15183803

9. Mrugacz M, Bakunowicz-Lazarczyk A, Sredzinska-Kita D. "Use of optical coherence tomography in myopia." *J Pediatr Ophthalmol Strabismus*. 2004 May-Jun;41(3):159-62. PMID: 15206601

10. Espinoza G, Rosenblatt B, Harbour JW. "Optical coherence tomography in the evaluation of retinal changes associated with suspicious choroidal melanocytic tumors." *Am J Ophthalmol*. 2004 Jan;137(1):90-5. PMID: 14700649

11. Hougaard JL, Kessel L, Sander B, Kyvik KO, Sorensen TI, Larsen M. "Evaluation of heredity as a determinant of retinal nerve fiber layer thickness as measured by optical coherence tomography." *Invest Ophthalmol Vis Sci*. 2003 Jul;44(7):3011-6. PMID: 12824246

12. Kanamori A, Escano MF, Eno A, Nakamura M, Maeda H, Seya R, Ishibashi K, Negi A. "Evaluation of the effect of aging on retinal nerve fiber layer thickness measured by optical coherence tomography." *Ophthalmologica*. 2003 Jul-Aug;217(4):273-8. PMID: 12792133

13. Mok KH, Lee VW, So KF. "Retinal nerve fiber layer measurement of the Hong Kong chinese population by optical coherence tomography." J Glaucoma. 2002 Dec;11(6):481-3. PMID: 12483090

General Information

1. Browning DJ, Fraser CM. "Intraobserver variability in optical coherence tomography." Am J Ophthalmol. 2004 Sep;138(3):477-9. PMID: 15364235

2. Wong AC, Chan CW, Hui SP. "Relationship of Gender, Body Mass Index, and Axial Length with Central Retinal Thickness Using Optical Coherence Tomography." Eye. 2004 Jul 16 PMID: 15258609

3. Gurses-Ozden R, Teng C, Vessani R, Zafar S, Liebmann JM, Ritch R. "Macular and retinal nerve fiber layer thickness measurement reproducibility using optical coherence tomography (OCT-3)." J Glaucoma. 2004 Jun;13(3):238-44. PMID: 15118470

4. Paunescu LA, Schuman JS, Price LL, Stark PC, Beaton S, Ishikawa H, Wollstein G, Fujimoto JG. "Reproducibility of nerve fiber thickness, macular thickness, and optic nerve head measurements using Stratus OCT." Invest Ophthalmol Vis Sci. 2004 Jun;45(6):1716-24. PMID: 15161831

5. Schuman JS, Wollstein G, Farra T, Hertzmark E, Aydin A, Fujimoto JG, Paunescu LA. "Comparison of optic nerve head measurements obtained by optical coherence tomography and confocal scanning laser ophthalmoscopy." Am J Ophthalmol. 2003 Apr;135(4):504-12. PMID: 12654368

6. Villain MA, Greenfield DS. "Peripapillary nerve fiber layer thickness measurement reproducibility using optical coherence tomography." Ophthalmic Surg Lasers Imaging. 2003 Jan-Feb;34(1):33-7. PMID: 12570002

7. Soliman MA, Van Den Berg TJ, Ismaeil AA, De Jong LA, De Smet MD. "Retinal nerve fiber layer analysis: relationship between optical coherence tomography and red-free photography." Am J Ophthalmol. 2002 Feb;133(2):187-95. PMID: 11812421



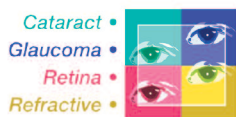

Carl Zeiss Meditec AG

Goeschwitzer Str. 51-52
07745 Jena
Germany
Telefon: +49 (0) 36 41 / 2 20-3 33
Telefax: +49 (0) 36 41 / 2 20-2 82
info@meditec.zeiss.com
www.meditec.zeiss.com

Carl Zeiss Meditec Inc.

5160 Hacienda Drive
Dublin, CA 94568
USA
Toll Free: 800-342-9821
Phone: 925-557-4100
Fax: 925-557-4101
info@meditec.zeiss.com
www.meditec.zeiss.com